



A Rare Constellation of Multiple Allergies, Chronic Urticaria, Micronutrient Deficiencies, and Multisystem Manifestations of Colorectal Motility Disorder in a Teenage Girl



OPEN ACCESS

*Correspondence:

Dr. Ramnik Patel, MD., Department of Pediatrics and Pediatric Surgery, Postgraduate Institute of Child Health & Research and KT Children Govt University Teaching Hospital, Rajkot 360001, Gujarat, India, Tel: 07956896641;

E-mail: ramnik@doctors.org.uk; ORCID: <http://orcid.org/0000-0003-1874-1715>

Received Date: 06 Jan 2026

Accepted Date: 31 Jan 2026

Published Date: 02 Feb 2026

Citation:

Govani DR, Mehta AR, Midha PK, Govani ND, Panchasara NG, Patel RR, et al. A Rare Constellation of Multiple Allergies, Chronic Urticaria, Micronutrient Deficiencies, and Multisystem Manifestations of Colorectal Motility Disorder in a Teenage Girl. WebLog J Allergy. wja.2026.b0201. <https://doi.org/10.5281/zenodo.18512768>

Copyright© 2026 Dr. Ramnik Patel. This is an open access article distributed under the Creative Commons Attribution License, which permits unrestricted use, distribution, and reproduction in any medium, provided the original work is properly cited.

Govani DR¹, Mehta AR², Midha PK³, Govani ND¹, Panchasara NG¹, Patel RR¹ and Patel RV^{1*}

¹Department of Pediatrics and Pediatric Surgery, Postgraduate Institute of Child Health & Research and KT Children Govt University Teaching Hospital, Rajkot 360001, Gujarat, India

²Formerly Head, Department of Surgery at Tata Memorial Hospital, Mumbai, India

³J. Watumull Global Hospital & Research Centre, Delwara Road, Mount Abu, Rajasthan, India

Abstract

Multisystem presentations in adolescents often lead clinicians down fragmented diagnostic pathways. Chronic urticaria, multiple allergies, and micronutrient deficiencies are typically approached through immunological or nutritional frameworks, while gastrointestinal dysmotility is often siloed within gastroenterology. This case highlights the diagnostic complexity and systemic interplay between immune dysregulation, nutritional compromise, and colorectal motility disorder in a teenage girl whose symptoms spanned dermatological, gastrointestinal, autonomic, and neurocognitive domains. The case underscores the importance of holistic, cross-specialty evaluation in adolescents with chronic, unexplained multisystem symptoms. This case highlights a rarely documented pathophysiological axis linking gastrointestinal dysmotility, small intestinal bacterial overgrowth, increased intestinal permeability, mast-cell activation, and systemic allergic manifestations. The patient's multisystem symptoms—including fatigue, dizziness, bloating, and early satiety—were ultimately traced to a self-reinforcing loop involving immune dysregulation and nutritional compromise. Her recovery was achieved through coordinated multidisciplinary care.

Keywords: Multiple Allergies; Chronic Spontaneous Urticaria; Micronutrient Deficiencies; Colorectal Motility Disorder; Pediatric Dysmotility; Delayed Colonic Transit; Anorectal Dysfunction; Mast-Cell-Mediated Disease; Immune-Gut Axis; Adolescent Multisystem Disease; Functional Gastrointestinal Disorder; Nutritional Malabsorption; Iron Deficiency; Vitamin D Deficiency; Zinc Deficiency; Multidisciplinary Management; Complex Chronic Illness in Adolescence; Gastrointestinal Dysmotility; Atopy and Dysmotility Overlap; Rare Pediatric Case

Introduction

Adolescents presenting with chronic urticaria, multiple allergies, and gastrointestinal symptoms often undergo fragmented evaluations across dermatology, immunology, and gastroenterology. However, emerging evidence suggests that these domains may be interconnected through shared pathophysiological mechanisms involving mast-cell activation, intestinal permeability, and neuromuscular dysfunction [1-6].

Colorectal motility disorders in paediatric populations are frequently under-recognised, yet they can produce profound systemic effects—ranging from nutritional compromise to immune dysregulation [6, 7, 8]. Ileocecal valve dysfunction and delayed colonic transit may predispose to small intestinal bacterial overgrowth (SIBO), ileal inflammation, and increased intestinal permeability (“leaky gut”), amplifying antigen exposure and mast-cell activation [9-10]. This cascade can manifest as chronic urticaria, histamine intolerance, and multisystem symptoms including fatigue, dizziness, and early satiety [2, 3, 11, 12, 13].

Micronutrient deficiencies—particularly iron, vitamin D, and zinc—may further impair epithelial integrity and neuromuscular coordination, perpetuating the cycle of dysmotility and immune activation [5, 9, 11]. In this case, we describe a rare and diagnostically challenging constellation of chronic urticaria, multiple allergies, micronutrient deficiencies, and multisystem manifestations

of colorectal motility disorder in a teenage girl, highlighting the importance of integrated, multidisciplinary assessment.

Case Presentation

A 13-year-old girl presented with chronic spontaneous urticaria, multiple food and environmental allergies, fatigue, abdominal pain, bloating, early satiety, and alternating constipation with overflow diarrhea. She was born at term following an uneventful pregnancy, normal antenatal scans, and an uncomplicated vaginal delivery. She passed urine and meconium promptly after birth.

Intermittent symptoms began at 3 years of age, including constipation, abdominal pain, bloating, recurrent vulvovaginitis, urinary tract infections, histamine intolerance, bronchospasms, urticaria, and multiple allergies. These episodes were initially infrequent but became more frequent and severe after the age of 10 years, particularly following 2.5 years of prolonged homeopathic treatment for chronic urticaria and recurrent urinary tract infections. Her parents, frustrated by conflicting diagnoses and intermittent steroid prescriptions from multiple specialists, sought alternative therapies. During this period, she received several courses of antibiotics, analgesics, antispasmodics, antihistamines, and muscle relaxants, all providing only temporary relief.

At around this time, she developed abdominal pain following the passage of hard, sausage-like stools, lasting several minutes and persisting for 3–4 months. One morning, she experienced acute urethral pain without urinary urgency, frequency, hematuria, or pyuria. Urinalysis, microscopy, and culture were normal. She subsequently developed urethro-vaginal reflux (vaginal voiding), reporting that urine appeared to flow retrograde from the urethra into the vagina after micturition. This was associated with recurrent vulvovaginitis characterised by inflammation, redness, oedema, swelling, and tenderness of the vulva and vagina. Pain was sometimes triggered after leaving the washroom, on standing, or when water touched the vulva during washing. She also experienced intermittent severe perineal pain centred over the perineal body, vulva, and vagina.

Symptom improvement with avoidance of suspected food allergens, and recurrence upon re-exposure, raised the possibility of allergic urethritis. However, immunologists considered isolated allergic reactions confined to the vulva, vagina, and perineum

unlikely in the absence of systemic manifestations. Pain episodes typically began during or after micturition and lasted 1–2 hours, with symptom-free intervals in between. Occasionally, pain occurred independently of micturition.

Her symptoms significantly affected school attendance, physical activity, and psychosocial wellbeing. There was no history of eating disorder, intentional dietary restriction, or psychosocial stressors. Family history was notable for atopy and autoimmune thyroid disease.

Despite comprehensive health insurance, the patient had been evaluated by numerous clinicians—including general practice, pediatrics, allergy, dermatology, immunology, rheumatology, respiratory medicine, urology, gynecology, gastroenterology, psychology, naturopathy, ayurveda, and homeopathy—and had undergone extensive investigations. A remote consultation with the paediatric urology team at Great Ormond Street Hospital resulted in a diagnosis of bowel–bladder dysfunction, with no indication for invasive urodynamic studies. Intensive biofeedback therapy, dietary modification, and lifestyle changes were recommended. A separate American consultation suggested possible interstitial cystitis and advised cystoscopy and biopsy.

Laboratory investigations showed hemoglobin of 10.4 g/dL, consistent with anemia of chronic disease. ESR, CRP, biochemical profile, coeliac serology (tTG), HLA-B27 PCR, rheumatoid factor, ANA, PTH, and thyroid function tests were all normal. Immunoglobulin screening was normal except for elevated IgE at 447 IU/mL (normal <64), confirming atopy without evidence of systemic mast-cell disease. She had deficiencies in iron, calcium, magnesium, vitamin D, and zinc, along with hair thinning and impaired concentration. Urinalysis and culture, stool calprotectin and culture, and vaginal smear and culture were all normal (Figure 1).

Extensive serum allergy testing demonstrated sensitisation to multiple inhalant, contact, food, and drug allergens (Figure 2), with summary and quantitative reports (Figures 3 and 4).

Ultrasound of the abdomen and pelvis was normal except for rectosigmoid and colonic stool and gas loading (Figure 5). Abdominal and pelvic radiographs confirmed rectosigmoid and colonic fecal and gas loading (Figure 6). Micturating cystourethrogram (MCUG)



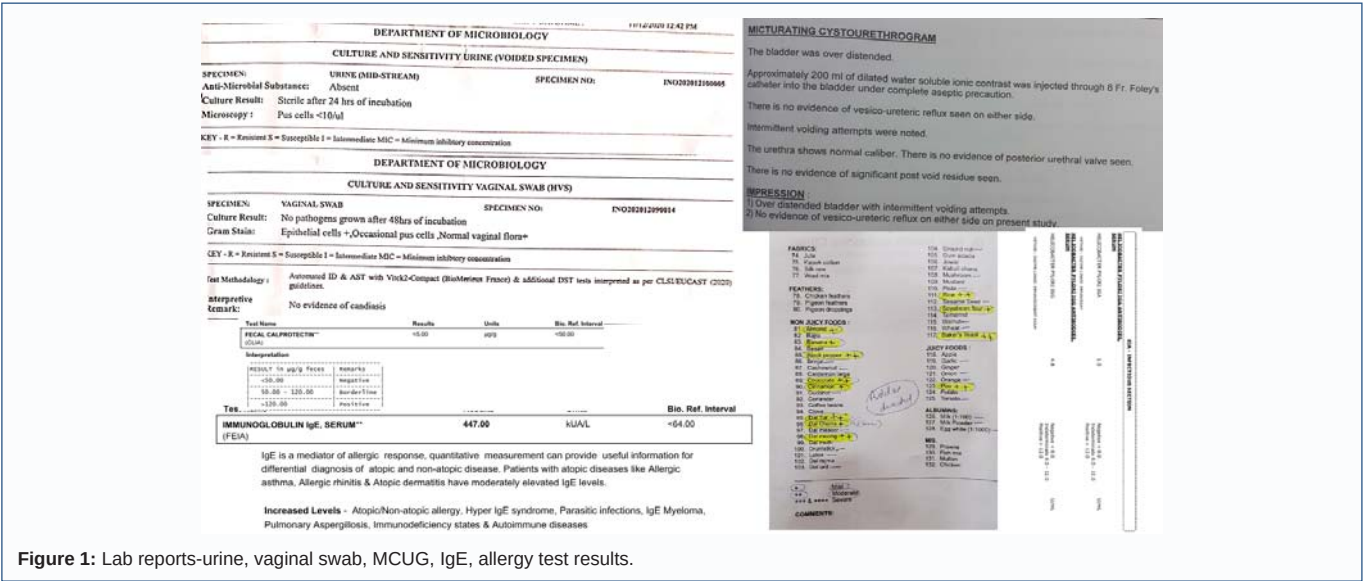

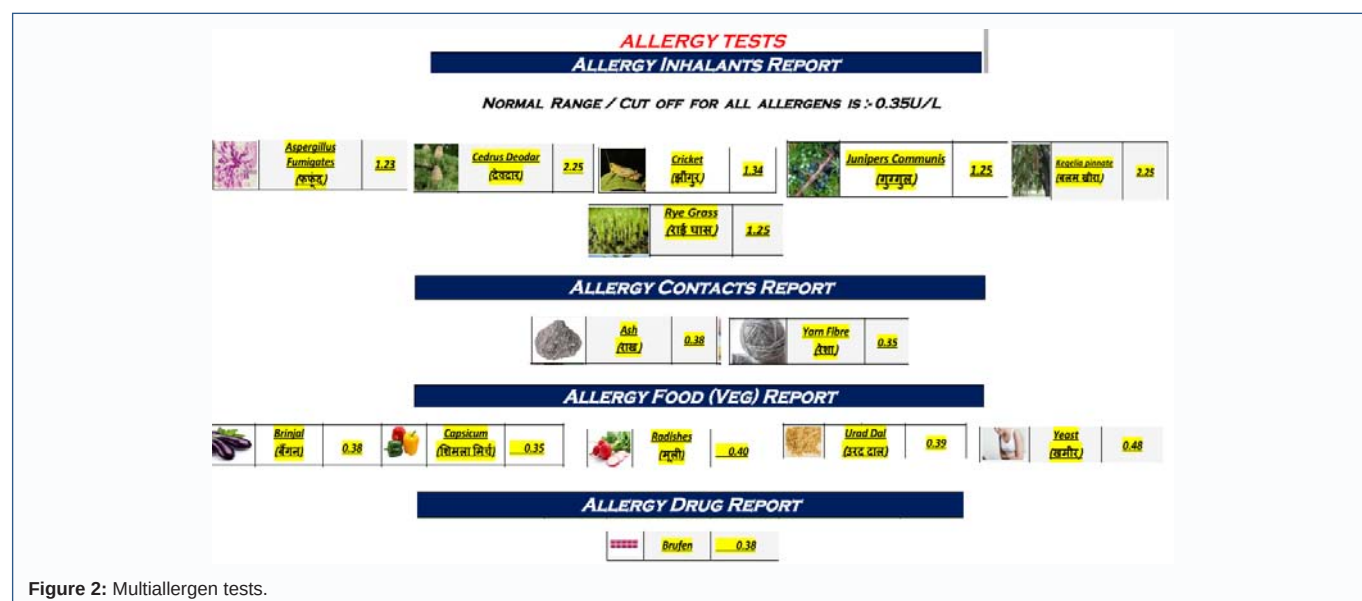

Figure 2: Multiallergen tests.

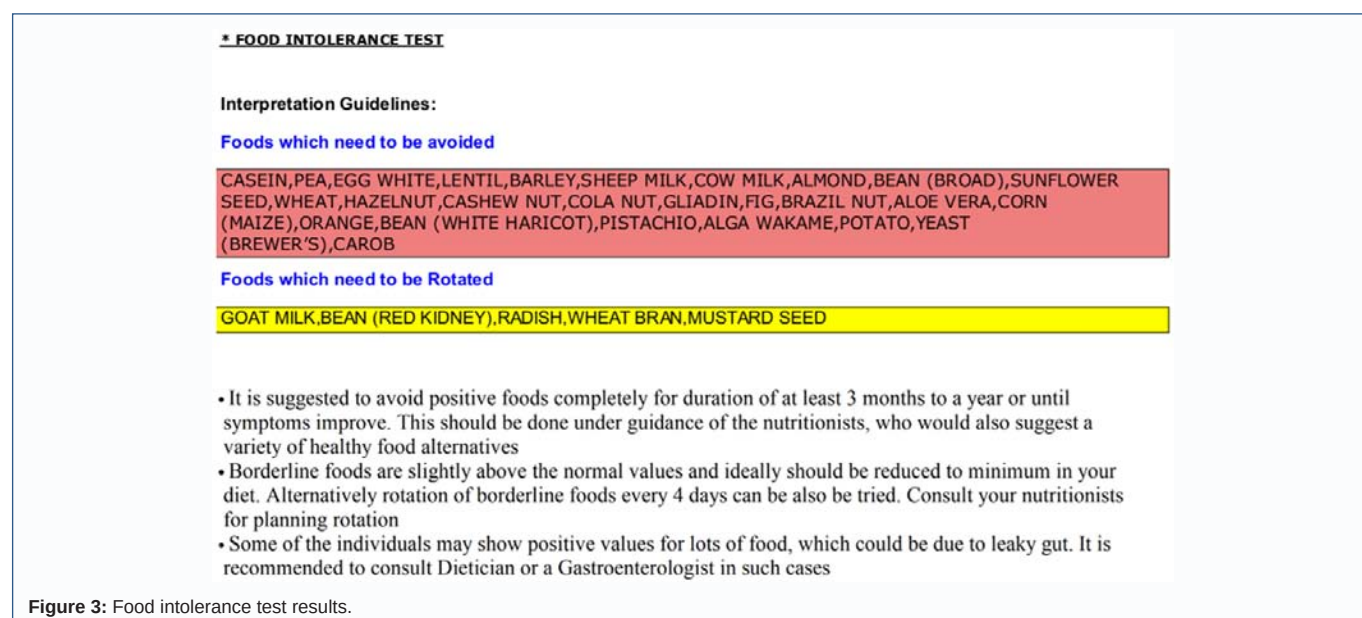

Figure 3: Food intolerance test results.

was normal (Figure 7). Cystoscopy and biopsies were normal. Colonoscopy with superficial mucosal biopsies showed non-specific inflammation secondary to fecal retention. Upper gastrointestinal endoscopy and biopsies were normal, and Helicobacter pylori testing was negative. MRI of the abdomen and pelvis showed bilateral sacroiliac joint inflammation, which resolved with treatment, and confirmed rectosigmoid and colonic loading.

Differential diagnoses included mast-cell activation syndrome, coeliac disease, inflammatory bowel disease, eating-disorder-related malnutrition, connective-tissue disorder with dysmotility, primary colorectal motility disorder, and chronic idiopathic constipation with secondary nutritional compromise.

The parents discovered our published work on colorectal secretomotility disorders and allergic urethritis and contacted us seeking diagnostic clarification and management guidance. On examination, the patient (height 5 ft 5 in, weight 41 kg) had

palpable fecalomas in the left lower quadrant, with rectosigmoid and left colonic fecal loading. Colonic transit studies and anorectal manometry demonstrated markedly delayed colonic transit and anorectal dyssynergia, with impaired rectoanal coordination and reduced propulsive force. Contrast enema showed a transition zone at the rectosigmoid junction and severe ileocecal reflux, despite previously normal endoscopic and radiological findings, consistent with colorectal motility disorder (Figure 8). Dietetic assessment confirmed adequate caloric intake but poor micronutrient absorption. Dermatology review confirmed chronic spontaneous urticaria. Immunology review supported mast-cell-mediated hypersensitivity without systemic mastocytosis.

Management and Outcome

Management options included either continued conservative therapy or diagnostic and therapeutic transanal modified extended anorectal myomectomy with endosurgical procedures. After detailed counselling, the patient and her parents opted for conservative

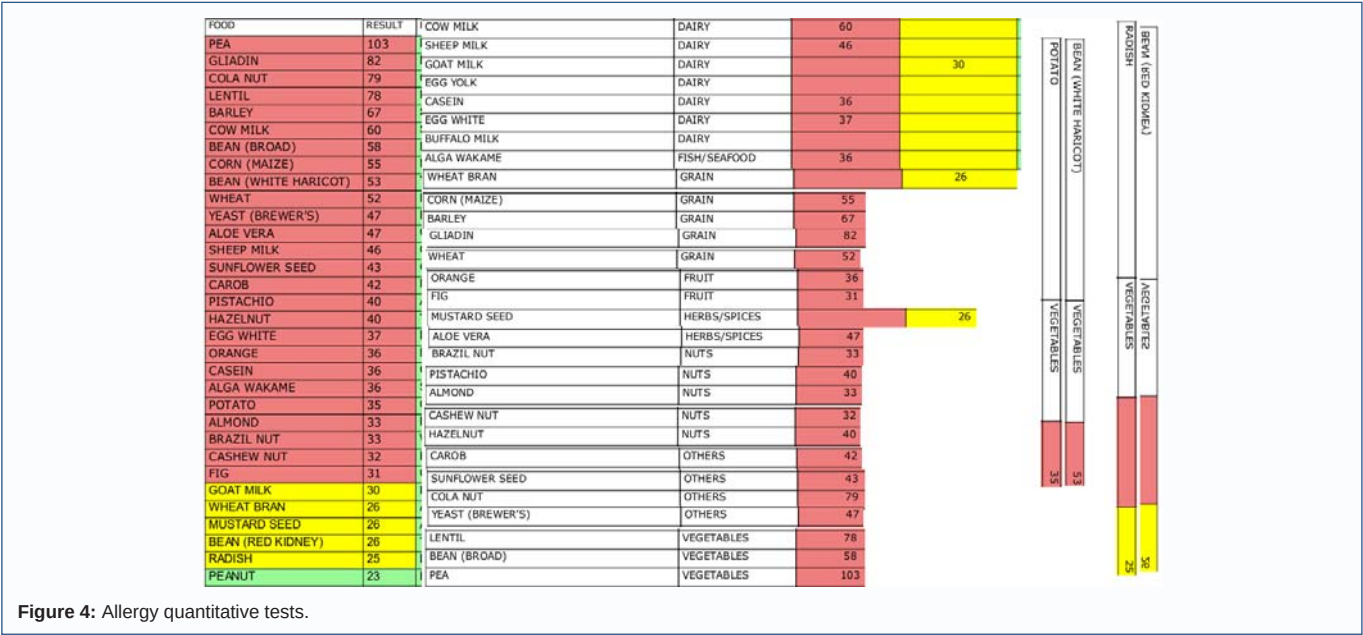

Figure 4: Allergy quantitative tests.

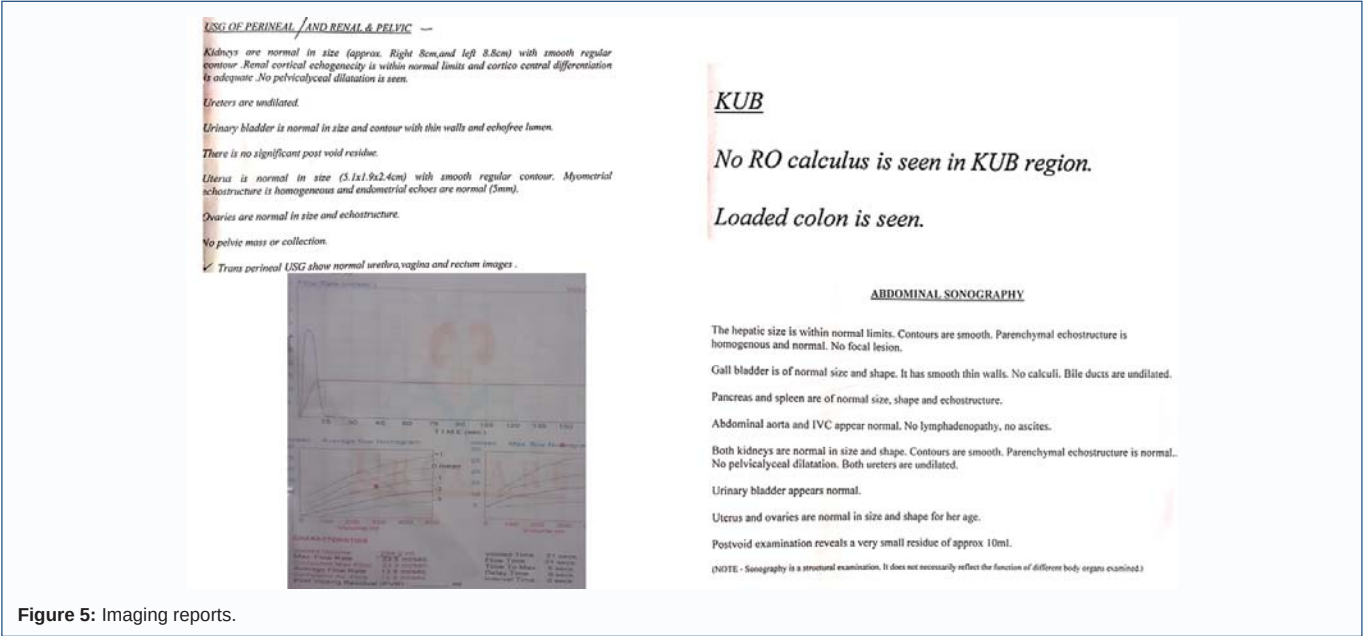

Figure 5: Imaging reports.

management initially, with the understanding that surgical intervention could be pursued at a later stage if required.

A comprehensive, multidisciplinary plan was implemented. This included dietary and lifestyle modification, intensive biofeedback therapy, pelvic floor physiotherapy, and a structured bowel regimen tailored to address delayed colonic transit and anorectal dyssynergia. Antihistamines were gradually tapered and discontinued over the following weeks. Micronutrient deficiencies were corrected through targeted supplementation of iron, vitamin D, calcium, magnesium, and zinc. Holobiotic therapy (pre-, pro-, and post-biotics) was introduced to support gut microbial balance and intestinal barrier function.

Dietetic review confirmed adequate caloric intake but poor micronutrient absorption, guiding ongoing nutritional support. Dermatology review reaffirmed the diagnosis of chronic spontaneous

urticaria, while immunology assessment supported mast-cell-mediated hypersensitivity without evidence of systemic mastocytosis. Regular follow-up ensured coordinated care across gastroenterology, immunology, dermatology, dietetics, and physiotherapy.

Over a 48-month period, the patient experienced gradual and sustained improvement in gastrointestinal function, allergic symptoms, nutritional status, and overall quality of life. All symptoms—including abdominal pain, bloating, early satiety, constipation, overflow diarrhea, vulvovaginal discomfort, and urticaria—resolved completely. Her school attendance normalised, physical activity improved, and cognitive symptoms such as impaired concentration resolved. She successfully completed her secondary school examinations (GCSE) and is now preparing for her A-Level examinations.

With long-term stability achieved, the patient and her family

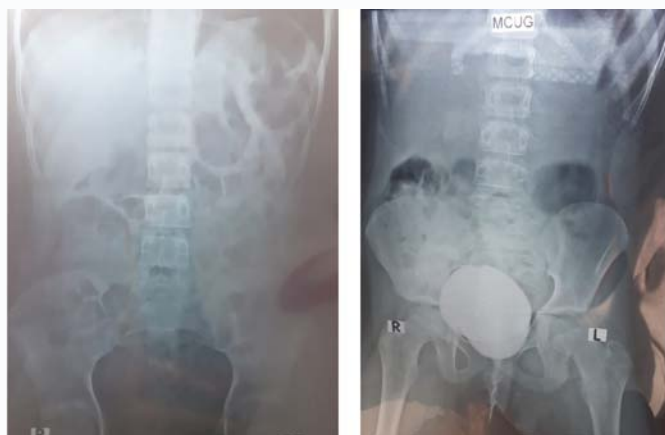

Figure 6: Abdominal radiograph with left colon fecal loading, excessive gas and colonic distention and a normal MCUG.



Figure 7: Normal MCUG with physiological urethra-vaginal reflux/vaginal voiding and Pelvic radiograph showing rectosigmoid loading.



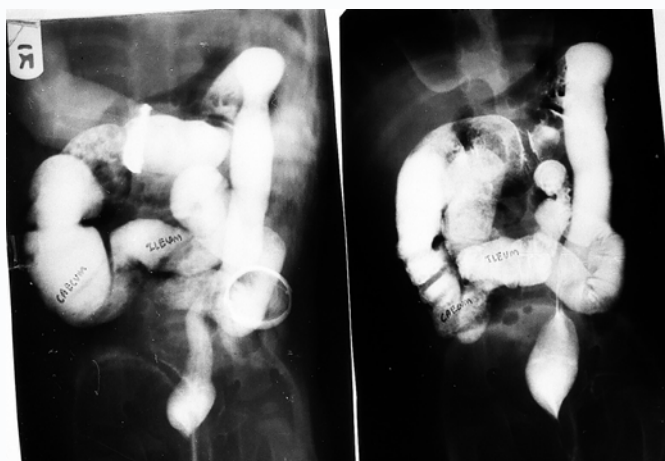

Figure 8: Contrast enema – Note transition zone at rectosigmoid junction with tapering, massive colonic distension and redundancy with gross ileocecal reflux into the terminal ileum.

have expressed interest in undergoing modified extended transanal anorectal myomectomy and endosurgical procedures prior to her transition to university, aiming to ensure durable bowel function and minimise the risk of symptom recurrence while living away from home.

Discussion

This case illustrates a rare but clinically important convergence of gastrointestinal dysmotility, immune dysregulation, micronutrient deficiency, and multisystem symptomatology in an adolescent.

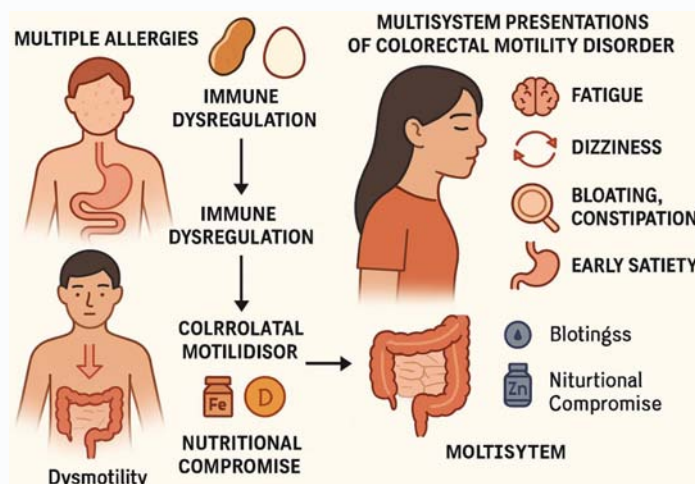

Figure 9: Graphical Abstract: Multisystem Interplay in a Teenage Girl with Colorectal Motility Disorder, Allergies, and Micronutrient Deficiencies.

A conceptual schematic illustrating the interconnected pathophysiology of chronic urticaria, multiple allergies, micronutrient deficiencies, and colorectal motility disorder. Arrows depict bidirectional relationships between immune dysregulation, nutritional compromise, and gastrointestinal dysmotility. Multisystem symptoms—including fatigue, dizziness, bloating, and early satiety—are shown as downstream effects of this interplay.

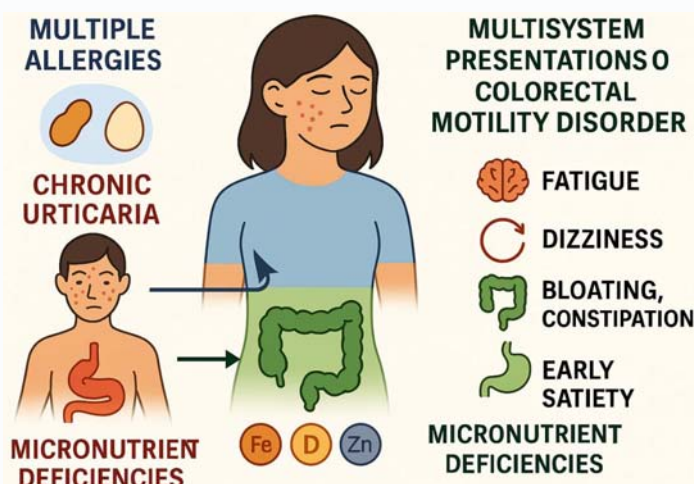

Figure 10: Color-Coded Organ-System Map: Multisystem Manifestations in a Teenage Girl.

Infographic showing organ-system involvement in a teenage girl with chronic urticaria, multiple allergies, micronutrient deficiencies, and colorectal motility disorder. Each system is color-coded: red for immune/skin (urticaria), blue for allergies, orange for gastrointestinal tract (dysmotility), and green for micronutrient compromise. Icons highlight systemic symptoms including fatigue, dizziness, bloating, and early satiety.

Although each component—chronic urticaria, multiple allergies, micronutrient deficiencies, and constipation—can occur independently, their simultaneous presence suggests a unifying pathophysiological axis rather than isolated disorders [2–5, 6].

Several Mechanisms may Explain this Constellation

Colorectal Dysmotility as the Upstream Driver

Delayed colonic transit and anorectal dyssynergia can significantly alter intraluminal pressure dynamics and impair the competence of the ileocecal valve [6–8, 11]. In adolescents, this dysfunction may be subtle and easily overlooked, yet it can create conditions that favor retrograde flow of colonic contents into the terminal ileum. This “ileocecal reflux” phenomenon is well recognised in motility disorders and provides a plausible mechanical substrate for downstream complications [7, 8].

Mechanistic anchor: Colorectal motility disorder → altered

transit + hypotensive ileocecal valve → ileocecal reflux + stasis.

Ileocecal Reflux, SIBO, and Ileal Inflammation

Retrograde movement of colonic bacteria into the small intestine, combined with prolonged small bowel transit, predisposes to small intestinal bacterial overgrowth (SIBO) [8–10]. SIBO is increasingly recognised in paediatric dysmotility and can produce abdominal pain, bloating, early satiety, and nutritional compromise [2, 6, 13]. Ileocecal valve dysfunction (hypotensive valve, impaired barrier) is associated with prolonged small bowel transit and higher risk of SIBO [7, 8].

In this patient, the clinical picture was consistent with SIBO-related dysbiosis and terminal ileal irritation, analogous to “backwash” phenomena described in inflammatory bowel disease, though here driven by motility rather than mucosal pathology [14].

Barrier Dysfunction and the “Leaky Gut” State

SIBO and ileal inflammation can disrupt epithelial tight junctions,

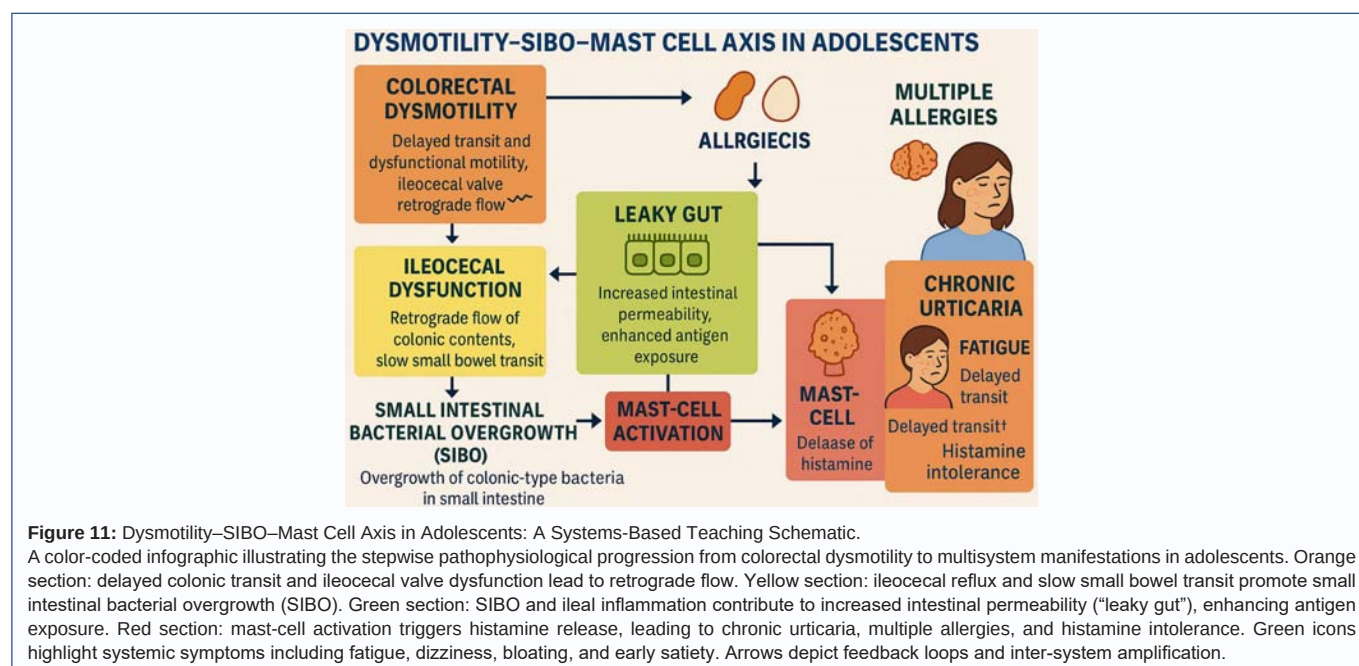

Figure 11: Dysmotility-SIBO-Mast Cell Axis in Adolescents: A Systems-Based Teaching Schematic.

A color-coded infographic illustrating the stepwise pathophysiological progression from colorectal dysmotility to multisystem manifestations in adolescents. Orange section: delayed colonic transit and ileocecal valve dysfunction lead to retrograde flow. Yellow section: ileocecal reflux and slow small bowel transit promote small intestinal bacterial overgrowth (SIBO). Green section: SIBO and ileal inflammation contribute to increased intestinal permeability ("leaky gut"), enhancing antigen exposure. Red section: mast-cell activation triggers histamine release, leading to chronic urticaria, multiple allergies, and histamine intolerance. Green icons highlight systemic symptoms including fatigue, dizziness, bloating, and early satiety. Arrows depict feedback loops and inter-system amplification.

increasing intestinal permeability [9, 10]. This "leaky gut" state enhances exposure of the mucosal immune system to dietary antigens, bacterial metabolites, and inflammatory mediators. In genetically or immunologically predisposed individuals, this can amplify systemic immune activation and contribute to mast-cell hyper-responsiveness [2, 3, 12, 13, 15].

Mast-Cell Activation, Histamine Intolerance, and Allergic Phenotypes

Mast cells play a central role in both gastrointestinal and cutaneous immune responses [3, 12, 13, 16]. Increased antigenic load from a permeable gut can trigger mast-cell degranulation, releasing histamine and other mediators that manifest as chronic urticaria, flushing, pruritus, and food-related reactions [2, 3, 12]. Mast cells influence enteric nerve signaling and may contribute to delayed transit and visceral hypersensitivity [13].

In this patient, the coexistence of chronic urticaria, multiple allergies, and gastrointestinal symptoms suggests a mast-cell activation phenotype, potentially exacerbated by impaired histamine degradation and increased luminal histamine from dysbiosis [2, 12, 13].

Micronutrient Deficiencies as Both Cause and Consequence

Iron, vitamin D, and zinc deficiencies are common in adolescents but take on added significance in the context of dysmotility and immune activation [5, 11].

- Iron and zinc are essential for epithelial repair and neuromuscular coordination [11].
- Vitamin D modulates immune tolerance and mast-cell stability [5].

Deficiencies may therefore perpetuate both dysmotility and immune dysregulation, creating a self-reinforcing cycle [5, 9, 11]. Micronutrient deficiencies may impair neuromuscular coordination of the colon, while dysmotility reduces nutrient absorption, creating

a self-perpetuating cycle [6, 11, 17].

A Multisystem Clinical Phenotype

The patient's fatigue, dizziness, cognitive slowing, and gastrointestinal symptoms reflect the systemic consequences of this interconnected axis [2-5, 9, 12]. Adolescents are particularly vulnerable to multisystem manifestations due to rapid growth, hormonal changes, and heightened nutritional demands [4, 5].

Importance of a Multidisciplinary Approach

This case underscores the limitations of single-specialty evaluation. Gastrointestinal dysmotility, allergic disease, and micronutrient deficiency are often managed in isolation, yet in complex cases they may represent different expressions of a shared underlying mechanism [2-5, 6-9, 18]. Early involvement of gastroenterology, immunology, dermatology, dietetics, and physiotherapy was essential in achieving clinical improvement.

Clinical Implications

This case highlights the need for clinicians to consider:

- Dysmotility as a potential driver of immune and nutritional abnormalities [6-8, 11].
- SIBO and ileocecal dysfunction in adolescents with unexplained multisystem symptoms [8-10].
- Mast-cell activation as a downstream effect of gut barrier dysfunction [2, 3, 9, 12, 13].
- The value of integrated care pathways in complex paediatric presentations [2-5, 6-9, 19].

Immune-Gut Axis Dysregulation

Chronic allergic inflammation may alter gut permeability and neuromuscular function, contributing to dysmotility [2-5, 9, 12, 13].

Adolescent Vulnerability

Rapid growth, hormonal changes, and psychosocial stressors may amplify multisystem presentations [4, 5, 14, 20].

Key Mechanisms Underpinning This Case

COLORECTAL DYSMOTILITY → ILEOCECAL DYSFUNCTION

Delayed transit increases intraluminal pressure. Impaired ileocecal valve tone permits retrograde flow of colonic contents. Creates a mechanical environment favouring reflux into terminal ileum.



ILEOCECA REFLUX → SIBO AND ILEAL INFLAMMATION

Retrograde movement of colonic bacteria into small intestine promotes SIBO. Stasis and dysbiosis contribute to mucosal irritation and "backwash-type" ileitis. Leads to fermentation, gas, bloating, and early satiety.



LEAKY GUT → MAST-CELL ACTIVATION/LEAKY GUT

Dysbiosis and ileal inflammation disrupt epithelial tight junctions. Enhanced permeability increases exposure to dietary antigens and microbial metabolites. Amplifies mucosal immune response.



MAST-CELL ACTIVATION → MULTIPLE ALLERGIES AND SYSTEMIC SYMPTOMS

Heightened immune reactivity exacerbates existing atopy and may promote new sensitivities. Systemic manifestations include fatigue, dizziness, headaches, and neurocognitive slowing.



MICRONUTRIENT DEFICIENCIES AS BOTH CAUSE AND CONSEQUENCE

Iron, vitamin D, and zinc deficiencies impair epithelial repair and neuromuscular coordination. Malabsorption from dysmotility and inflammation perpetuates deficiency.

A SELF-REINFORCING MULTISYSTEM LOOP

Dysmotility → SIBO → Leaky gut → Mast-cell activation → Allergic

Figure 12: Key Mechanisms: Dysmotility–SIBO–Mast Cell Axis in Adolescents.

A color-coded flowchart illustrating the interconnected pathophysiological cascade in a teenage girl with multisystem symptoms. Orange box: colorectal dysmotility and ileocecal valve dysfunction lead to retrograde flow. Yellow box: ileocecal reflux promotes small intestinal bacterial overgrowth (SIBO) and ileal inflammation. Green box: SIBO and mucosal irritation increase intestinal permeability ("leaky gut"), enhancing antigen exposure. Red boxes: mast-cell activation and histamine intolerance drive chronic urticaria, multiple allergies, and systemic symptoms. Teal box: micronutrient deficiencies (iron, vitamin D, zinc) impair epithelial repair and neuromuscular coordination. Blue box: the cycle reinforces itself through a feedback loop linking dysmotility, immune activation, and nutritional compromise.

This case emphasises the need for holistic, multidisciplinary assessment when adolescents present with chronic multisystem symptoms that do not fit neatly into a single specialty. In our patient, we hypothesise that colorectal motility disorder led to altered ileocecal dynamics, favoring ileocecal reflux and small intestinal bacterial overgrowth [6–8]. SIBO and terminal ileal inflammation likely contributed to increased intestinal permeability [9, 10], amplifying exposure to luminal antigens and bacterial products. This "leaky gut" state may have intensified pre-existing atopy, driving mast-cell activation, chronic urticaria, and a histamine-intolerance phenotype [2, 3, 12, 13], while dysmotility and inflammation impaired micronutrient absorption [5, 11]. The result was a self-reinforcing loop linking dysmotility, SIBO, leaky gut, immune dysregulation, and multisystem symptoms.

Learning Points/Take-Home Messages

- Colorectal motility disorders in adolescents can

present with multisystem symptoms, including allergic, dermatological, urological, nutritional, and neurocognitive manifestations, leading to diagnostic delay if evaluated in isolation.

- Ileocecal valve dysfunction and delayed colonic transit may predispose to ileocecal reflux, SIBO, and ileal inflammation, creating a cascade of gastrointestinal and immune dysregulation.
- Increased intestinal permeability ("leaky gut") can amplify mast-cell activation, contributing to chronic urticaria, histamine intolerance, and multiple food and environmental allergies.
- Micronutrient deficiencies (iron, vitamin D, zinc, magnesium, calcium) may be both a consequence of dysmotility and a driver of impaired epithelial repair,

immune imbalance, and neuromuscular dysfunction.

- **Recurrent vulvovaginitis, urethral pain, and urethro-vaginal reflux** can be secondary to severe constipation and pelvic floor dysfunction, and may mimic primary urological or gynecological pathology.
- **A multidisciplinary approach** is essential, integrating gastroenterology, immunology, dermatology, dietetics, physiotherapy, and psychology to address the interconnected mechanisms driving symptoms.
- **Conservative management**—including bowel retraining, biofeedback, micronutrient repletion, holobiotics, and lifestyle modification—can lead to complete symptom resolution, even in complex multisystem presentations.
- **Early recognition of the dysmotility-SIBO-mast-cell axis** may prevent years of fragmented care, unnecessary investigations, and inappropriate treatments.

Conclusion

This case demonstrates an unusual and diagnostically challenging convergence of multiple allergies, chronic spontaneous urticaria, micronutrient deficiencies, and significant colorectal motility disorder in an adolescent. The patient's multisystem symptoms initially appeared unrelated, yet ultimately reflected a shared pathophysiological interplay between immune dysregulation, impaired gastrointestinal motility, and secondary nutritional compromise. Her journey underscores the limitations of single-specialty assessment in complex paediatric presentations and highlights the value of early, coordinated, multidisciplinary care. Recognising these interconnected mechanisms can prevent delayed diagnosis, reduce unnecessary investigations, and improve long-term outcomes for young patients with similarly complex, overlapping conditions. This case demonstrates an unusual convergence of multiple allergies, chronic urticaria, micronutrient deficiencies, and colorectal motility disorder in a teenage girl. The multisystem nature of her presentation underscores the importance of early, integrated, multidisciplinary evaluation. Recognising the interconnected mechanisms between immune dysregulation, nutritional compromise, and gastrointestinal motility can prevent diagnostic delay and improve outcomes. This case highlights the complex interplay between immune dysregulation, micronutrient deficiency, and colorectal motility disorder in adolescence. Early recognition of multisystem patterns and coordinated multidisciplinary care are essential to avoid fragmented management and improve outcomes.

References

- Govani DJ, Govani ND, Govani DR, Panchasara NG, Patel RR, Midha PK, Correia RC, Patel RI. Successful conservative management of dysfunctional elimination syndrome associated with micronutrient deficiencies, recurrent juvenile allergic urethritis and penoscrotal edema. *Med Discoveries*. 2023; 2(1): 1018.
- Wang X, I W, He L, Luo S, Wang J, Jiang L, Long H, Zhao M, Lu Q. Abnormalities in gut microbiota and metabolism in patients with chronic spontaneous urticaria. *Front Immunol*. 2021; 12: 691304. doi:10.3389/fimmu.2021.691304
- Zuberbier T, Abdul Latiff AH, Abuzakouk M, et al. The international EAACI/GA²LEN/EuroGuiDerm/APAAACI guideline for the definition, classification, diagnosis, and management of urticaria. *Allergy*. 2022; 77(3): 734-766. doi:10.1111/all.15090
- Spergel JM. Epidemiology of atopic dermatitis and atopic march in children. *Immunol Allergy Clin North Am*. 2010; 30(3): 269-280. doi:10.1016/j.iac.2010.06.003
- Gupta A, Bush A, Hawrylowicz C, Saglani S. Vitamin D and the development of allergic disease: how important is it? *Clin Exp Allergy*. 2012; 42(6): 798-806. doi:10.1111/j.1365-2222.2011.03927.x
- Mugie SM, Benninga MA, Di Lorenzo C. Epidemiology of constipation in children and adults: a systematic review. *Best Pract Res Clin Gastroenterol*. 2011; 25(1): 3-18. doi:10.1016/j.bpg.2010.12.010
- Di Lorenzo C, Solzi GF, Flores AF, et al. Colonic motility in children with chronic constipation. *J Pediatr*. 2000; 136(3): 327-332. doi:10.1067/mpd.2000.103351
- Rao SSC, Patcharatkul T. Diagnosis and treatment of dyssynergic defecation. *J Neurogastroenterol Motil*. 2016; 22(3): 423-435. doi:10.5056/jnm16060
- Bischoff SC, Barbara G, Buurman W, et al. Intestinal permeability—a new target for disease prevention and therapy. *BMC Gastroenterol*. 2014; 14: 189. doi:10.1186/s12876-014-0189-7
- Weiss GA, Hennot T. Mechanisms and consequences of intestinal dysbiosis. *Cell Mol Life Sci*. 2017; 74(16): 2959-2977. doi:10.1007/s00018-017-2509-x
- Kleinman RE, Goulet OJ, Mieli-Vergani G, et al. *Walker's Pediatric Gastrointestinal Disease*. 6th ed. PMPH-USA; 2018.
- Sampson HA. Food allergy: past, present and future. *Allergy*. 2003; 58(8): 705-717. doi:10.1034/j.1398-9995.2003.00215.x
- Wong CK, Leung TF, Chu IM, et al. Aberrant activation profile of cytokines and mitogen-activated protein kinases in children with chronic spontaneous urticaria. *Br J Dermatol*. 2008; 158(5): 1054-1061. doi:10.1111/j.1365-2133.2008.08486.x
- Fukudo S. Stress and the gut: pathophysiology, clinical consequences, diagnostic approach and treatment options. *J Gastroenterol*. 2007; 42(8): 1-7. doi:10.1007/s00535-007-2045-1
- Patel R, Govani DR, Swamy KB, Midha PK, Govani ND, Panchasara NG, Patel RR, et al. Hemolytic uremic syndrome complicated with colonic and jejunal strictures in a toddler girl with hypoganglionosis. *WebLog J Pediatr*. 2025; wjp.2025.k2102.1:1-3. doi:10.5281/zenodo.17687294
- Govani DJ, Zapparackaite I, Singh SJ, Bhattacharya D, Swamy KB, Correia RC, Midha PK, Patel RV. Hypoganglionosis and isolated Crohn's disease of the terminal ileum presenting with perforation mimicking appendicular mass in a 72-year-old Asian lady. *SciBase Crit Care Emerg Med*. 2023; 1(1): 1002.
- Govani DR, Swamy KB, Midha PK, Govani ND, Panchasara NG, Patel RR, Patel RV. Neonatal isolated focal intestinal perforation in a preterm with hypoganglionosis. *SunText Rev Case Rep Image*. 2025; 6(4): 167. doi:10.51737/2766-4589.2025.167
- Singh H, Govani DR, Mehta AR, Midha PK, Govani ND, Panchasara NG, Patel RR, Patel RV. Fournier's gangrene in a boy with hypoganglionosis: prompt diagnosis and successful innovative medical treatment. *Scholastic Med Sci*. 2025; 2(11): 1-3.
- Zapparackaite I, Singh SJ, Bhattacharya D, Swamy KB, Correia RC, Midha PK, Govani DR, Patel RV. Long-segment prolonged right ureteric spasm following recent passage of stone simulating malignant stricture in a case of hypoganglionosis. *Ann Urol Nephrol*. 2023; 3(5). doi:10.33552/AUN.2023.03.000575
- Govani DJ, Trambadia RA, Chhaniara RA, Mirani ZR, Chhaniara AP, Midha PK, Swamy KB, Patel RV. Pre-operative diagnosis of infantile triad of Waugh's syndrome associated with hypoganglionosis: key radiological findings. *Health Child Pediatr SMP*. 2023; 1: 1-9.